CHALLA SRINIVAS REDDYA 20/09/2024 10:37:25

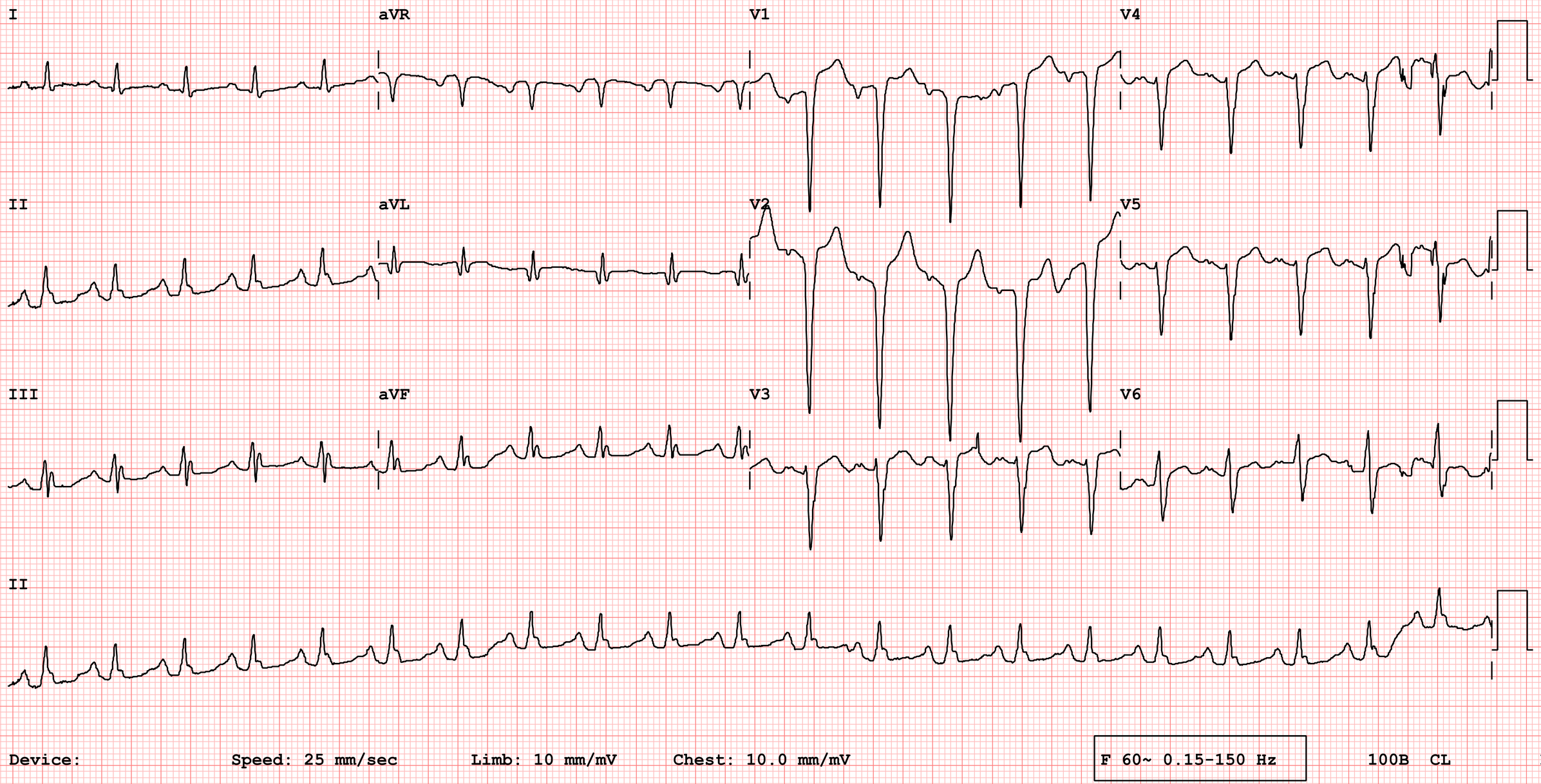
50 Years Male SRINIVASA HEART CENTRE,HNK,WGL.

Rate	128	. SINUS TACHYCARDIA.....rate> 99
RR	469	. PROBABLE LEFT ATRIAL ENLARGEMENT.....P >50mS, <-0.10mV V1
PR	167	. EXTENSIVE ANTERIOR INFARCT, ACUTE (LAD).....ST >0.20mV, V1-V6
QRSD	106	. BASELINE WANDER IN LEAD(S) II,III,aVR,aVF,V1,V3,V4,V6
QT	304	
QTcB	444	
QTcF	391	
--AXIS--		
P	69	
QRS	70	
T	-60	

- ABNORMAL ECG -

>>> Acute MI <<<

12 Lead; Standard Placement Unconfirmed Diagnosis



Device: Speed: 25 mm/sec Limb: 10 mm/mV Chest: 10.0 mm/mV F 60~ 0.15-150 Hz 100B CL P?